

MP Debray

Homme, 24 ans

Tumeur germinale non séminomateuse métastatique sous
chimiothérapie (bléomycine, étoposide, cisplatine)

Dyspnée d'aggravation progressive



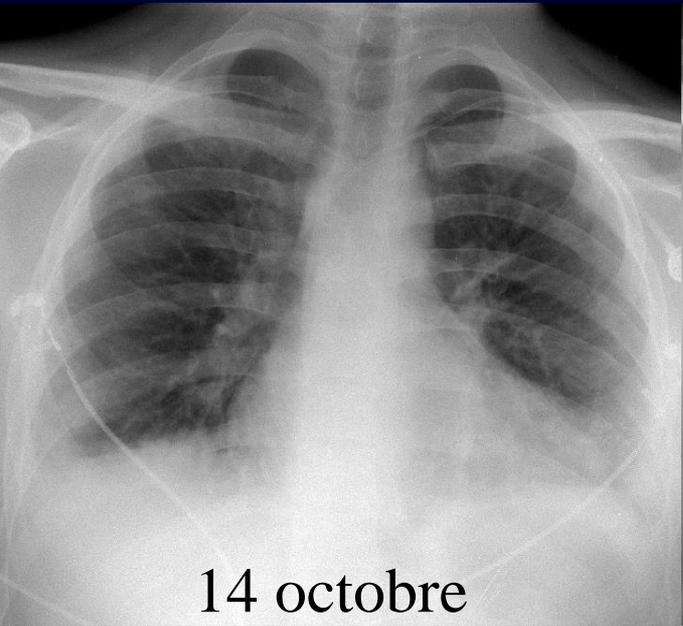

14 octobre



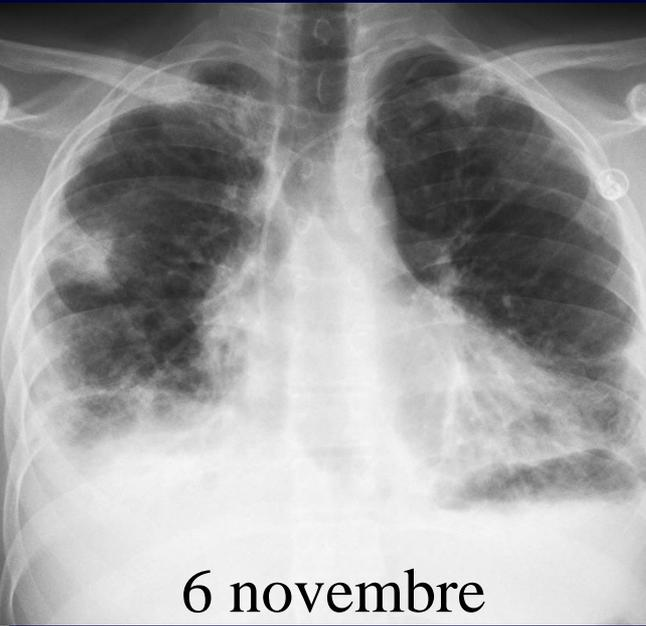

6 novembre



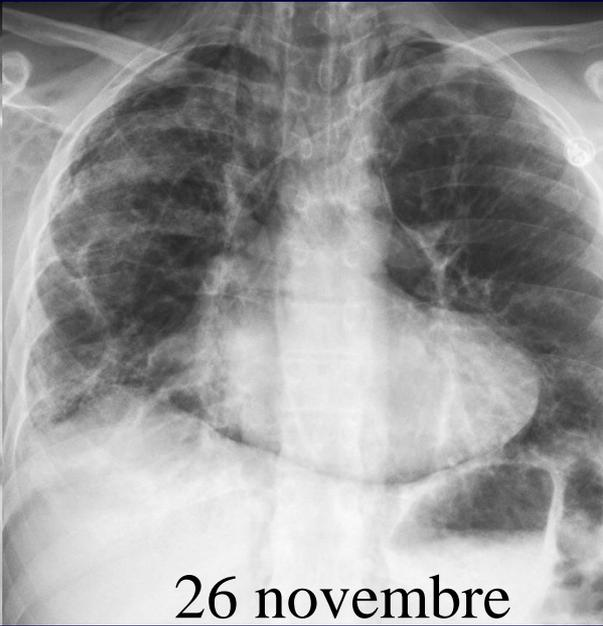

26 novembre





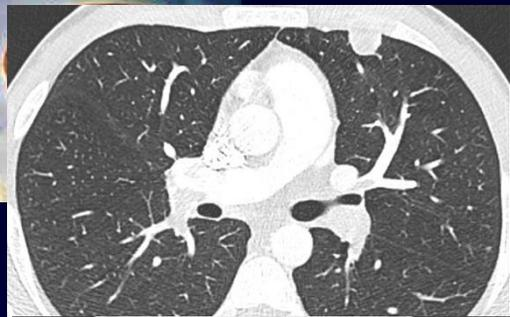

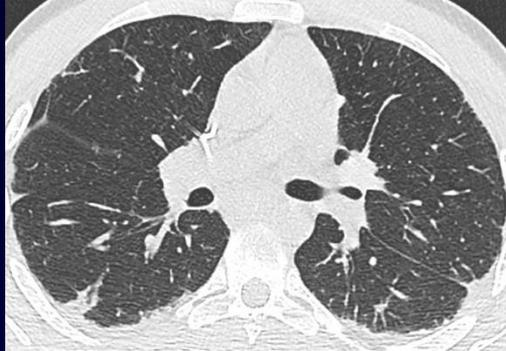

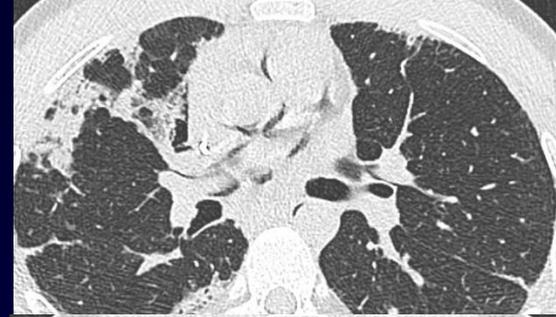

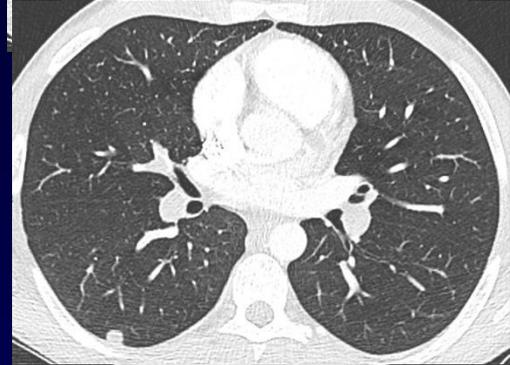

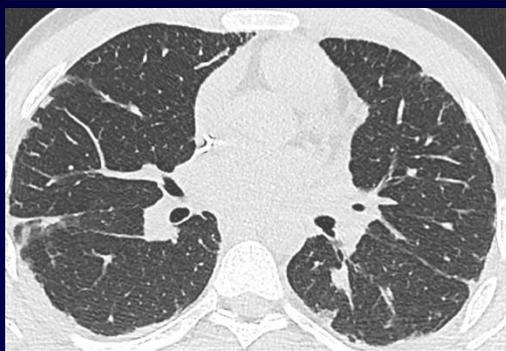

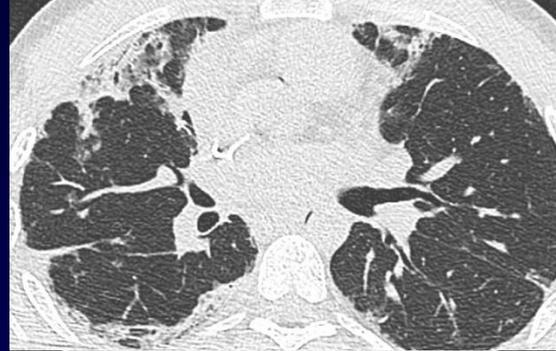

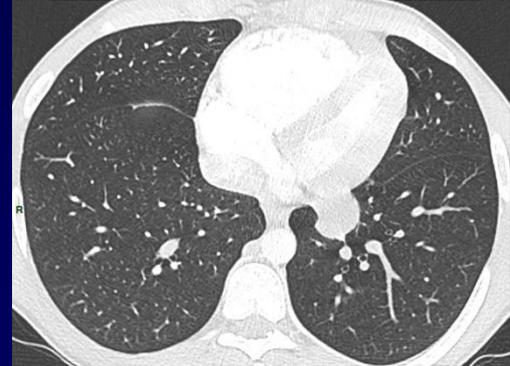

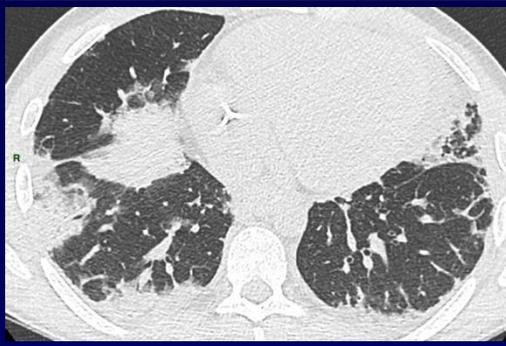

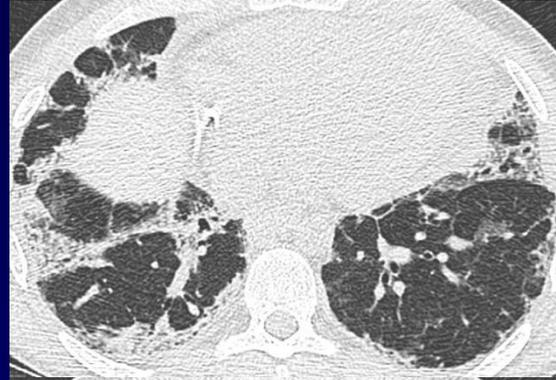

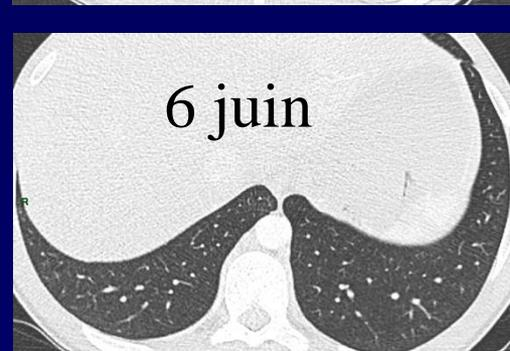

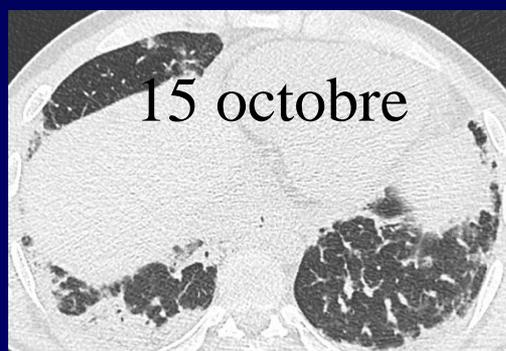

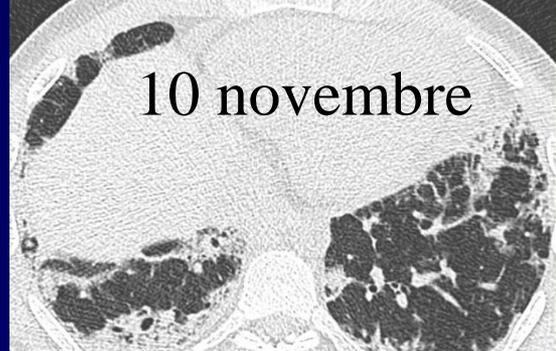

Diagnostic ?



Diagnostic

Pneumopathie organisée à la bléomycine